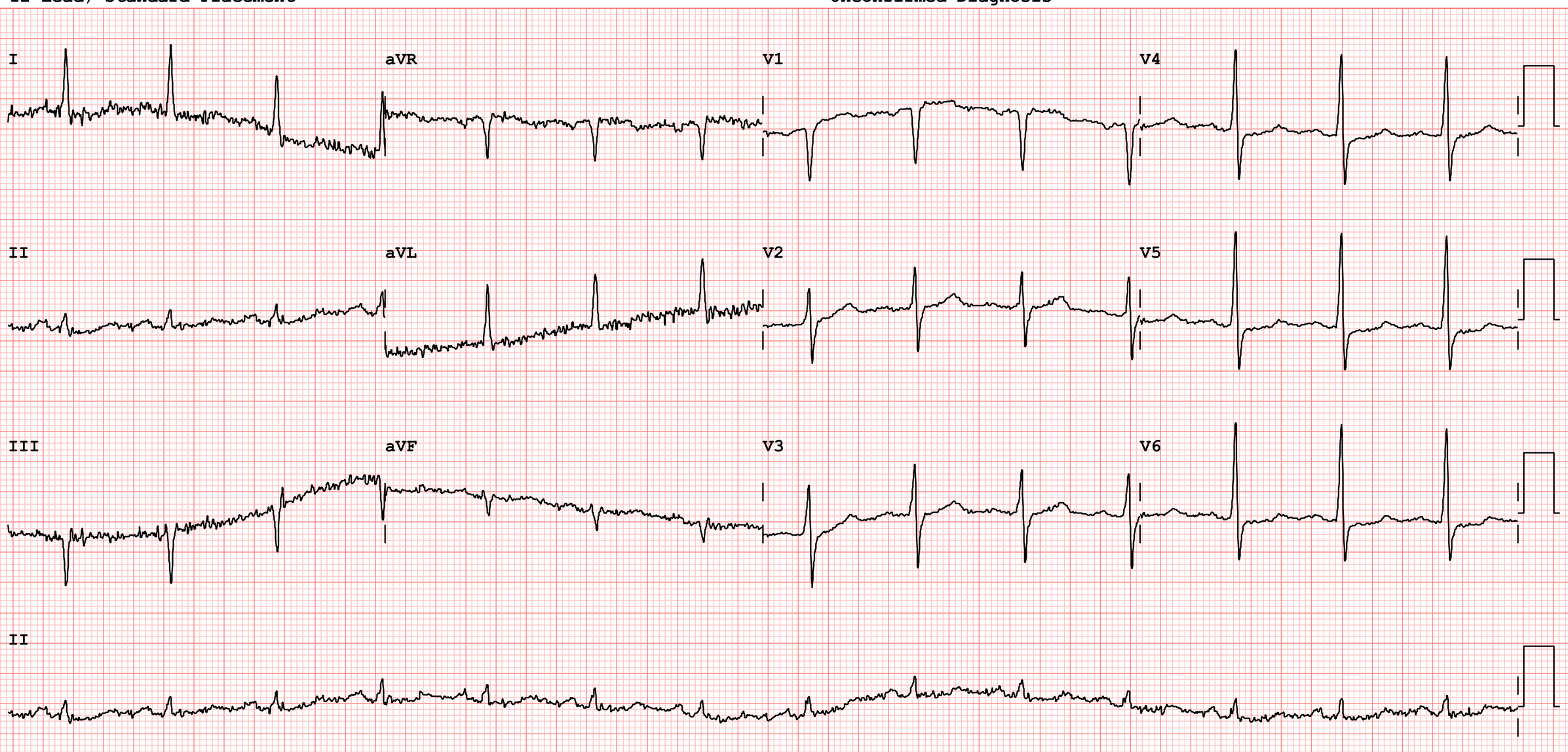
PONGOTI ASHOK RAO 17/05/2021 13:16:46

66 Years Male SRINIVASA HEART CENTRE,HNK,WGL.

Rate	86	. SINUS RHYTHM.....normal P axis, V-rate 50- 99
RR	698	. BORDERLINE REPOLARIZATION ABNORMALITY.....ST dep & abnormal T
PR	166	. ARTIFACT IN LEAD(S) I,II,III,aVR,aVL,aVF AND BASELINE WANDER IN LEAD(S) V3
QRSD	111	
QT	392	
QTcB	469	
QTcF	442	
--AXIS--		
P	51	
QRS	-5	
T	93	

- BORDERLINE ECG -

12 Lead; Standard Placement Unconfirmed Diagnosis



Device: Speed: 25 mm/sec Limb: 10 mm/mV Chest: 10.0 mm/mV F 60~ 0.15-150 Hz 100B CL P?